ONE PATIENT RESULT. BRAIN CANCER.

These MRI were taken before and after the Hyperhermia treatment, combined with low radiation dose.

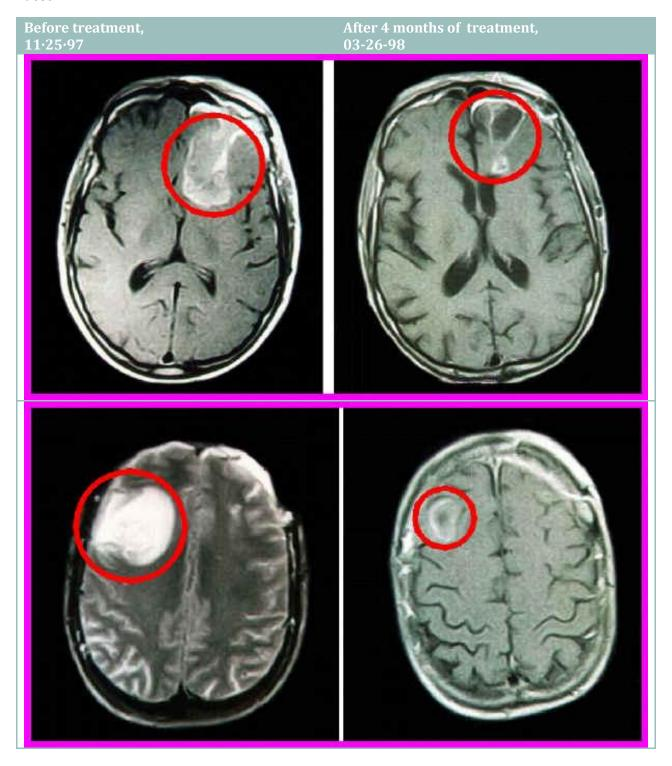

Bicher Cancer Institute, Los Angeles, California, U.S.A.